[pelvis]

- Bærer hvirvelsøjle
- Danner overgang mellem krop og underekstremitet



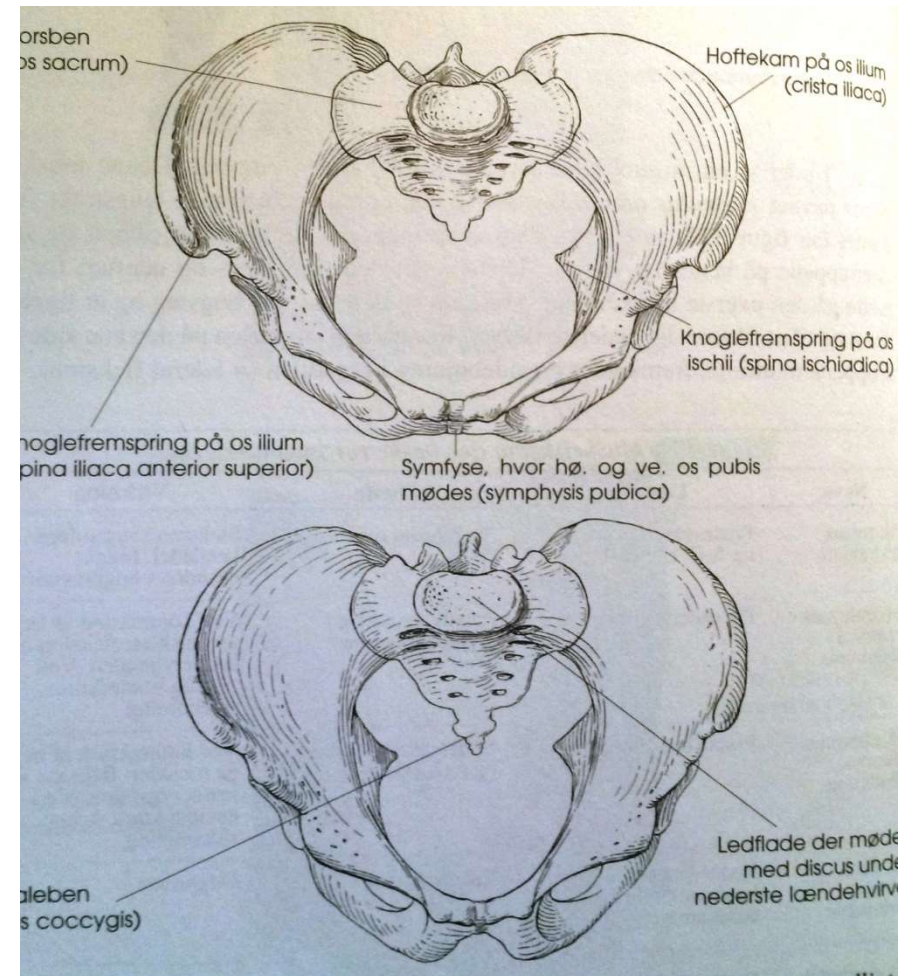

[pelvis]



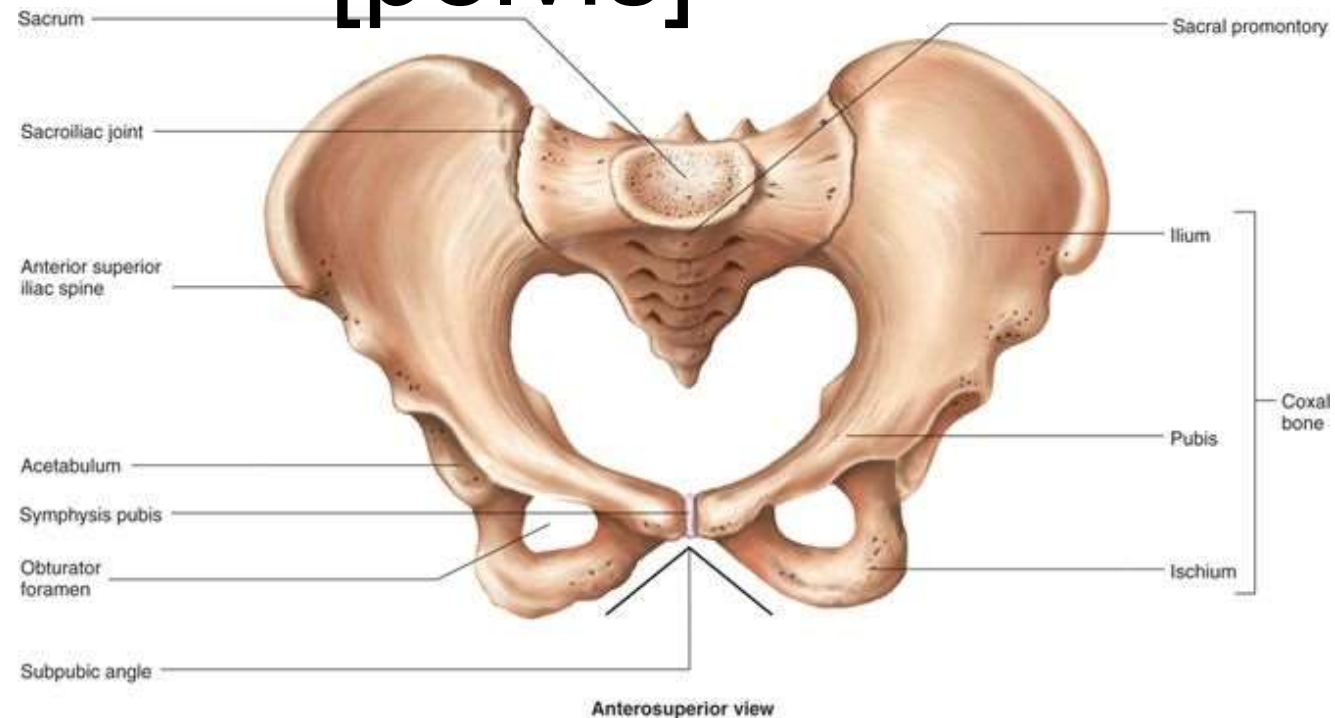

Knogler

- Os coxae (hofteben) = ilium + ischium + pubis
- Os ilium (tarmbenet)
- Os ischium (sædeben)
- Os pubis (skamben)
- Crista iliaca (hoftekammen)

[hofteled]

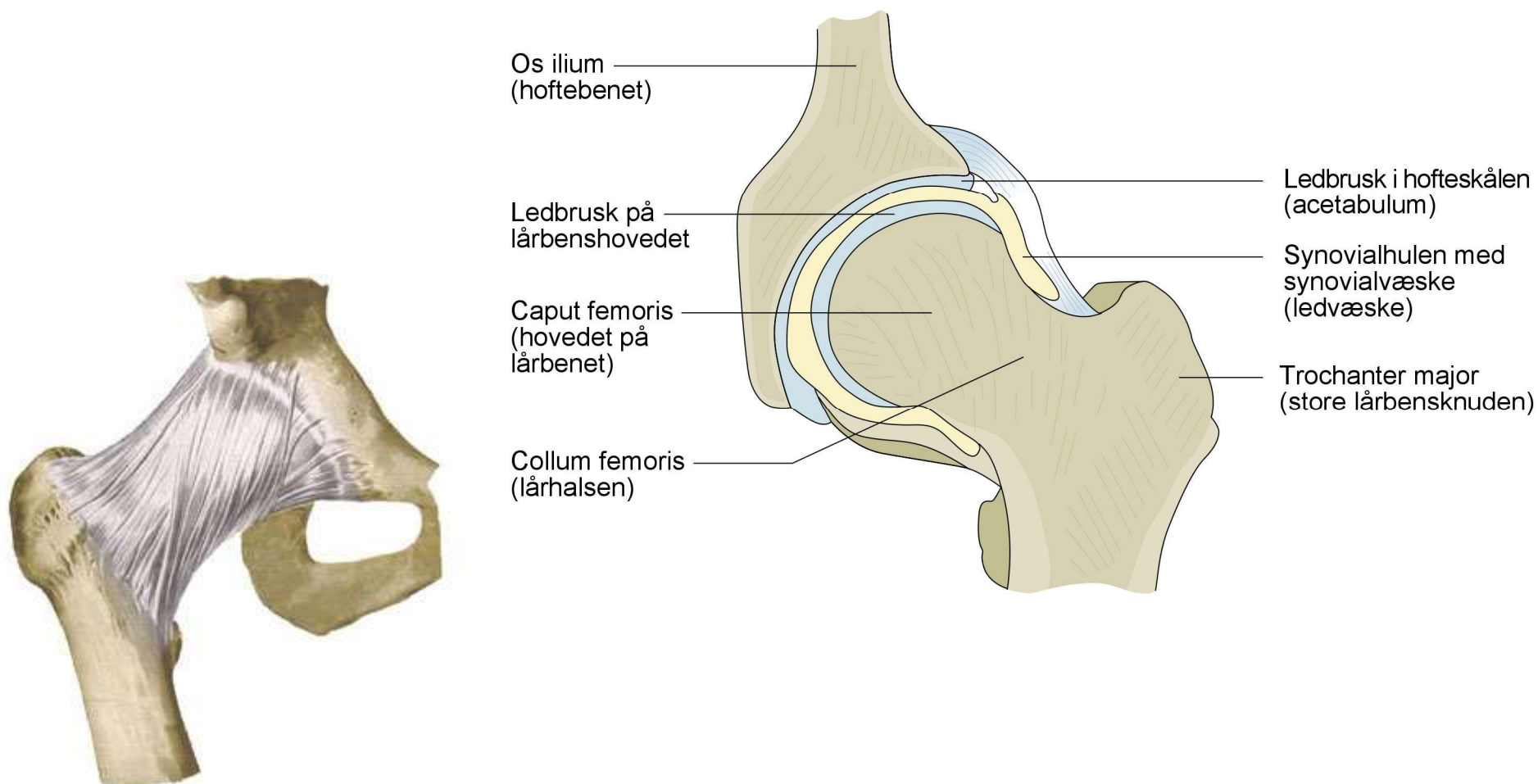

[musculus gluteus maximus]

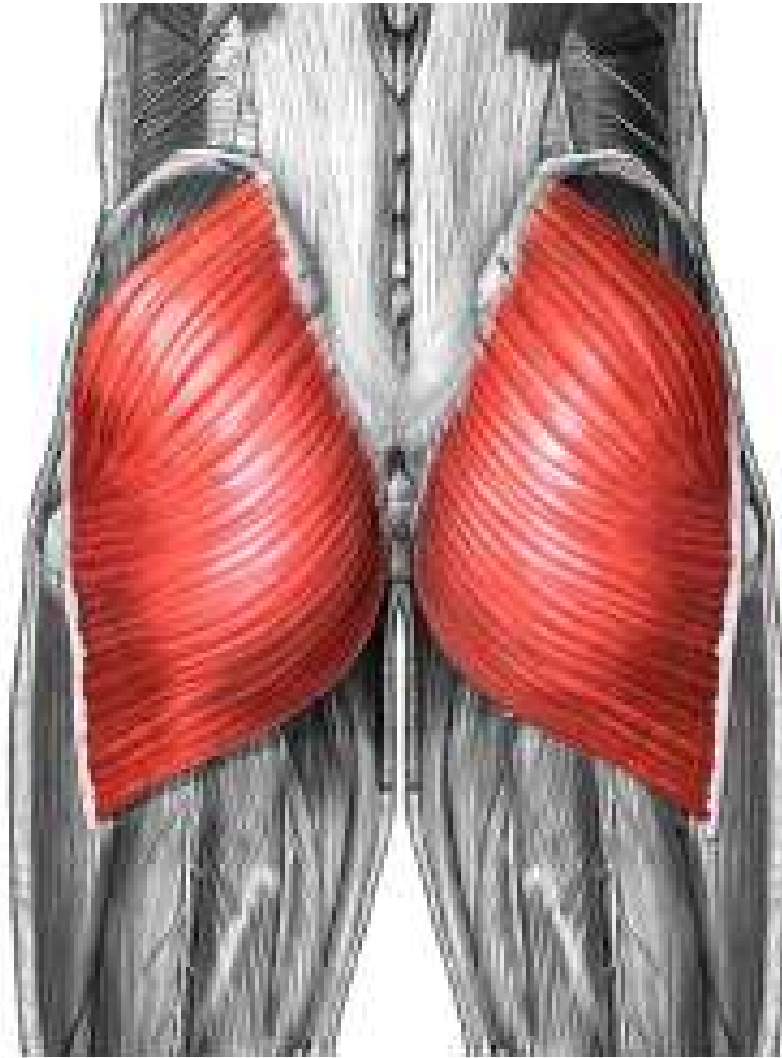

© Katrine Ydegaard · Solrose · 2018

[musculus gluteus medius og minimus]



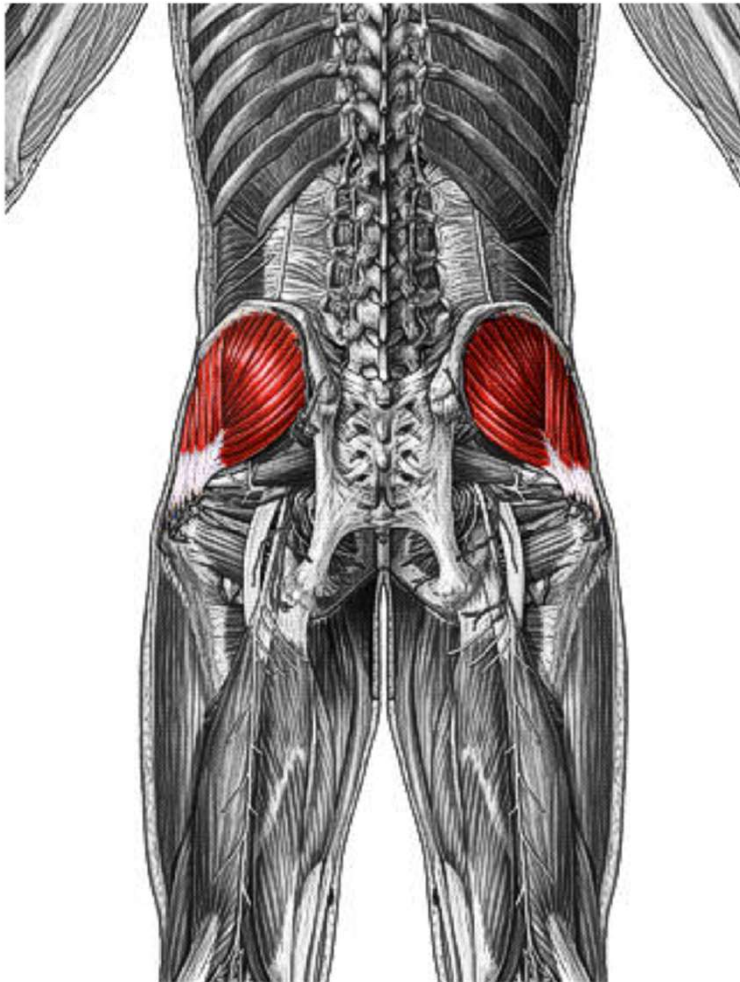

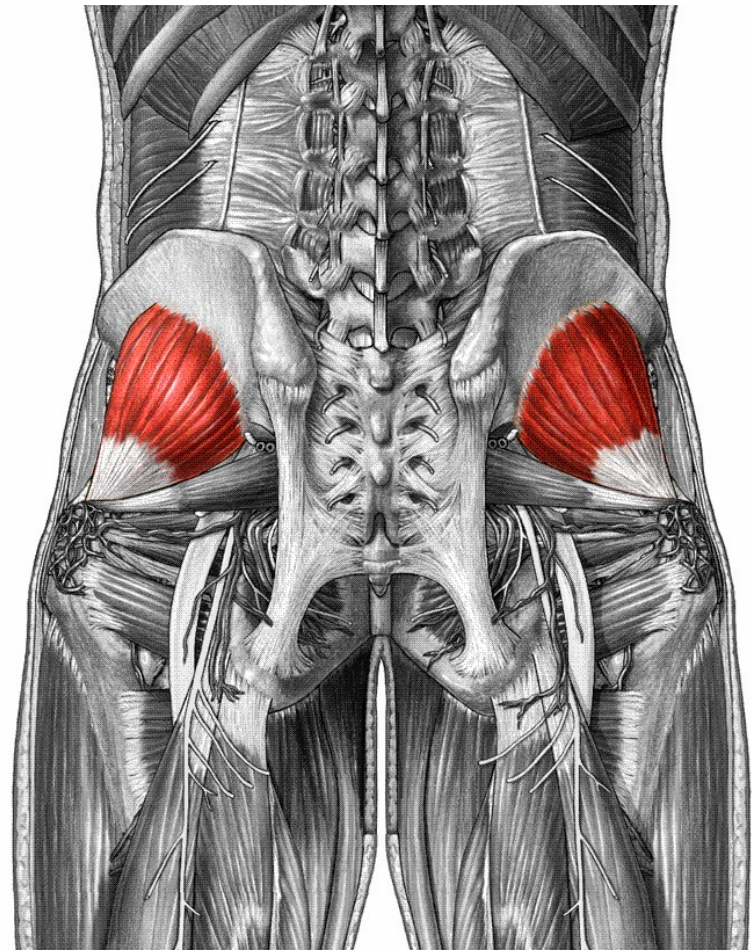

[musculus piriformis]



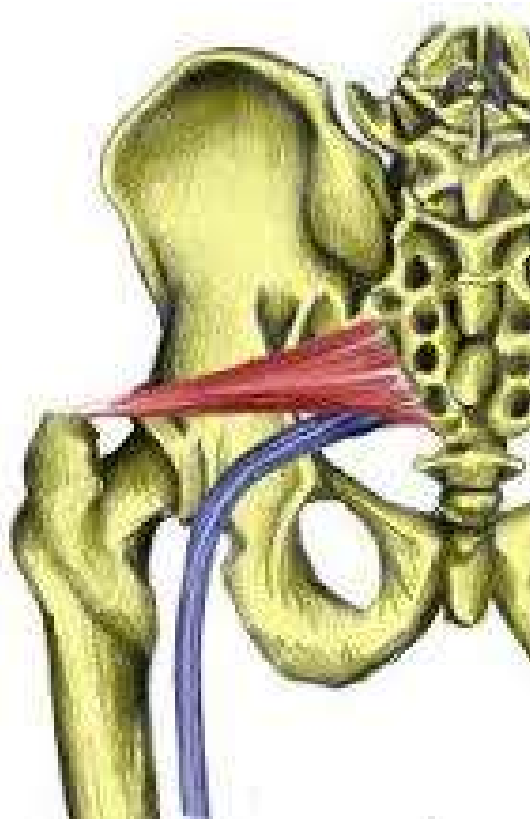

[musculus tensor fasciae latae]



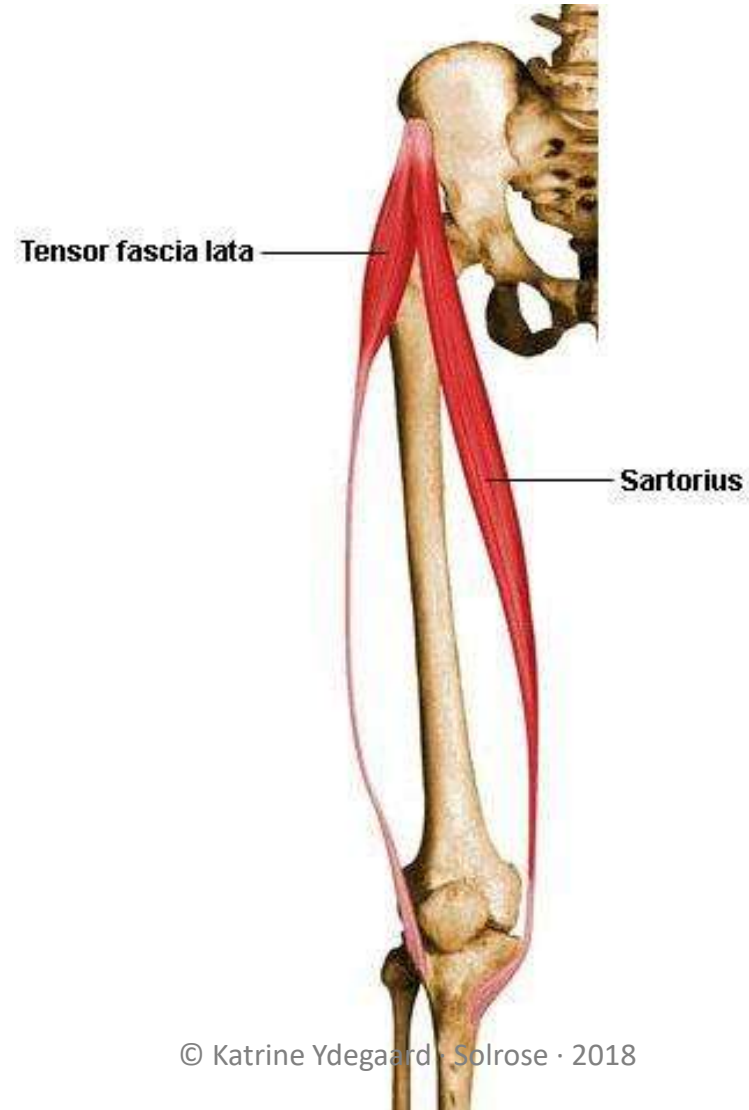

[musculus psoas major]



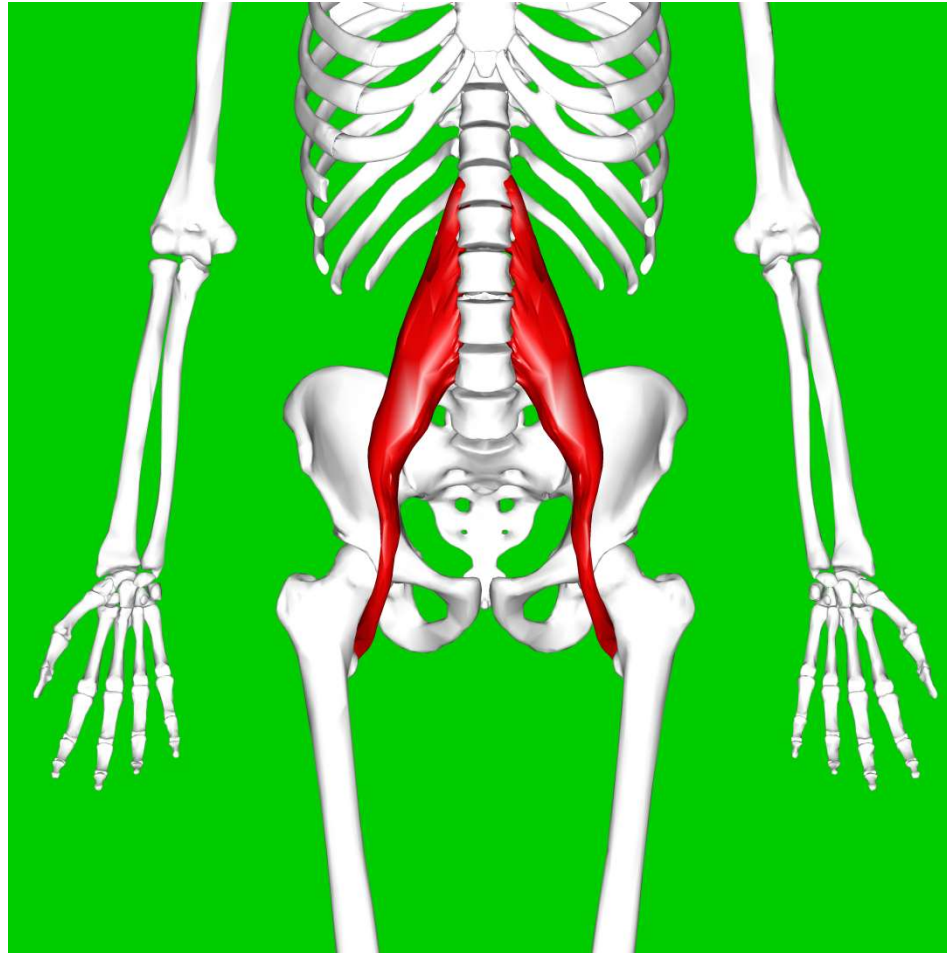

[musculus iliacus]

